

PATOLOGÍA GENERAL



Atlas interactivo de anatomía patológica

AUTORES Y DESARROLLADORES

**Nestor Lago, Mariano Fuentes, Alexia Huliev, Alberto Monserrat,
Aarón Navarrete, Virginia Perez, Daniel Abrams, Noelia Oviedo**

INDICE

2.ÍNDICE Y LEYENDA

3.PATOLOGÍA CELULAR

4.PATOLOGÍA CARDIOVASCULAR Y METABÓLICA

5.INFLAMACIÓN Y REPARACIÓN

6.INMUNOPATOLOGÍA

7.PATOLOGÍA INFECCIOSA

8.PATOLOGÍA AMBIENTAL Y DE GRUPOS ETAREOS

9.NEOPLASIA

LEYENDA DE SIMBOLOS



ÁREA



ESTRUCTURA



PROCESO



DESCRIPCIÓN



YOUTUBE

INDICE

2. AUTORES

3. PATOLOGÍA CELULAR

4. PATOLOGÍA CARDIOVASCULAR Y METABÓLICA

5. INFLAMACIÓN Y REPARACIÓN

6. INMUNOPATOLOGÍA

6. PATOLOGÍA INFECCIOSA

7. PATOLOGÍA AMBIENTAL Y DE GRUPOS ETAREOS

8. NEOPLASIA

9. AGRADECIMIENTOS

1.PATOLOGÍA CELULAR



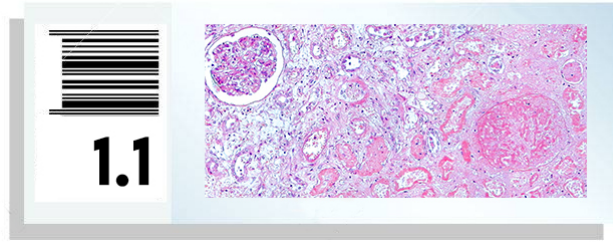

1.1 Riñón infarto Anémico



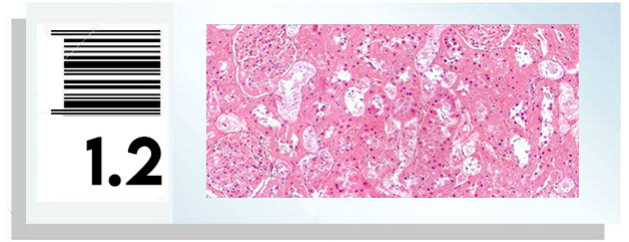

1.2 Riñón autólisis



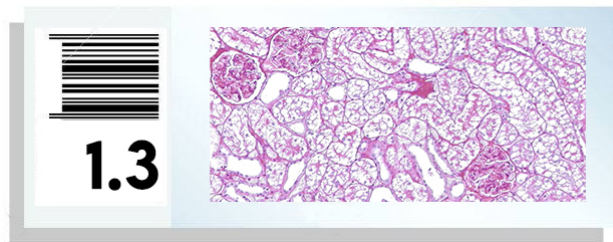

1.3 Riñón Nefrosis osmótica

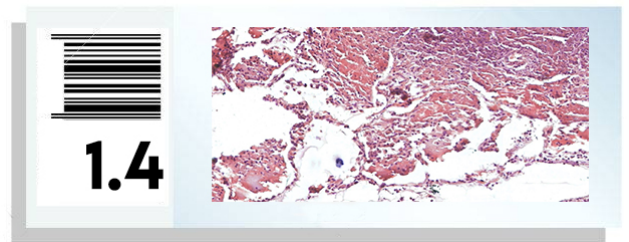

1.4 Pulmón Necrosis caseosa

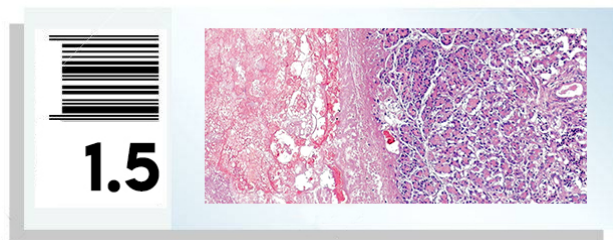

1.5 Páncreas - Citoesteatonecrosis

2.PATOLOGÍA CARDIOVASCULAR Y METABÓLICA



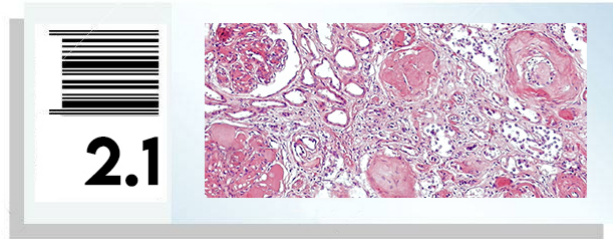

2.1 Riñón - Diabetes



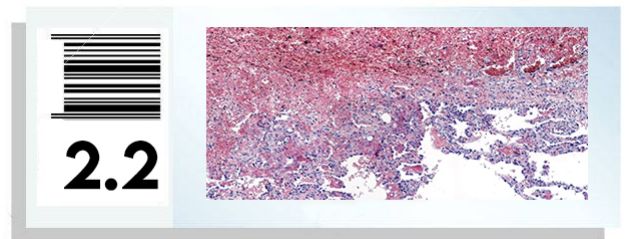

2.2 Pulmón - Infarto hemorrágico



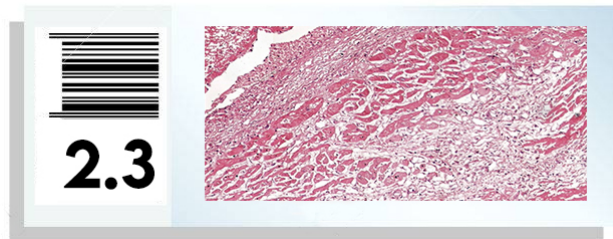

2.3 Corazón - Infarto de miocardio en evolución



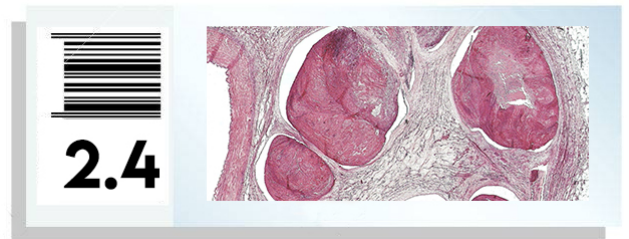

2.4 Paquete vascular - Trombosis recanalizada con trombo reciente



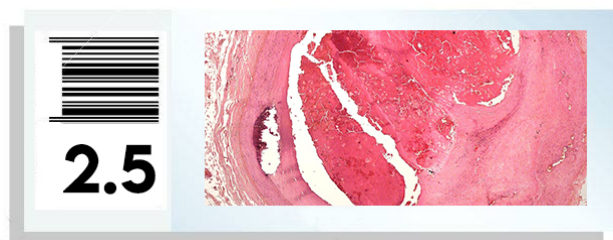

2.5 PVN - Trombosis arterial



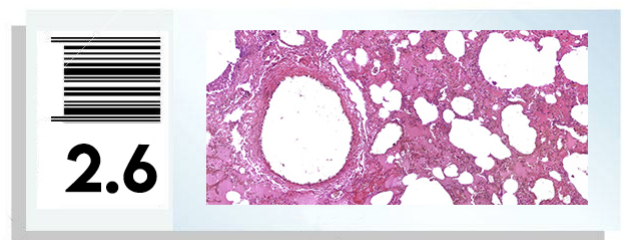

2.6 Pulmón - Congestión y edema

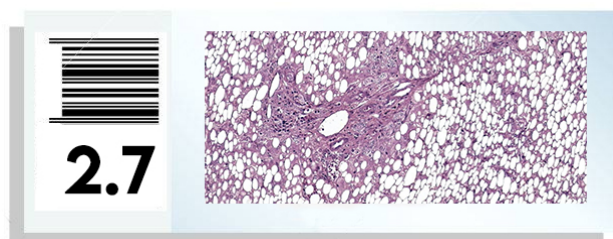

2.7 Hígado - Esteatosis

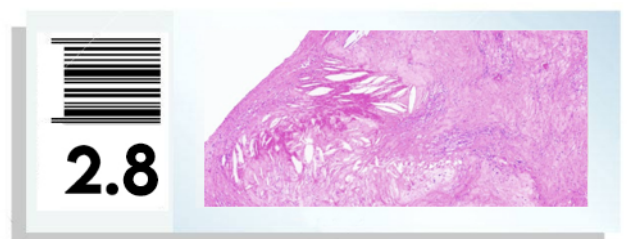

2.8 Arteria - Placa de Ateroma

3.INFLAMACIÓN Y REPARACIÓN



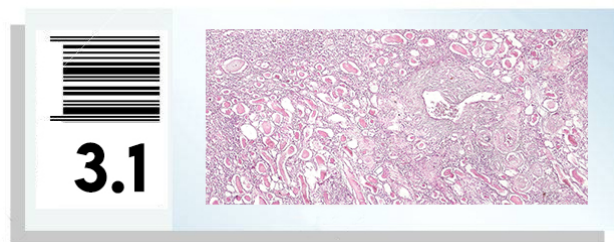

3.1 Riñón - Pielonefritis crónica



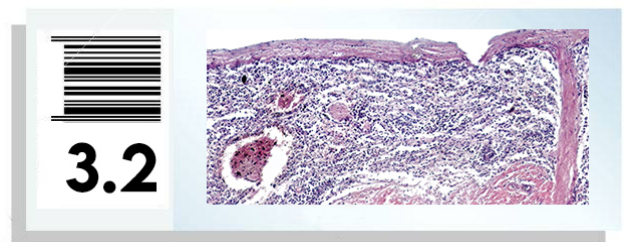

3.2 Bazo - Amiloidosis



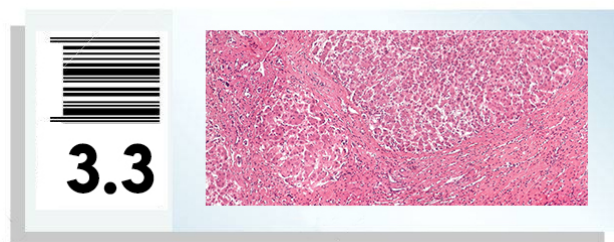

3.3 Hígado - Cirrosis micronodular



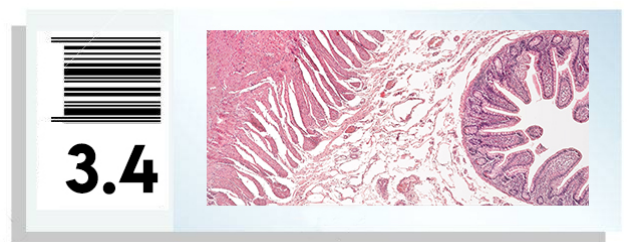

3.4 Intestino delgado - Peritonitis subaguda en organización

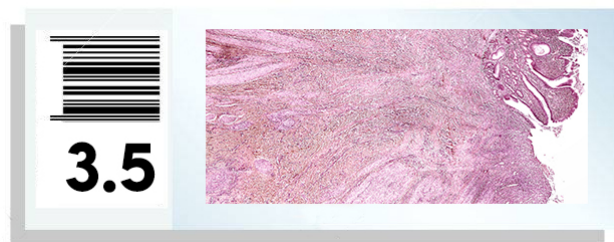

3.5 Estómago - Úlcera péptica crónica en actividad

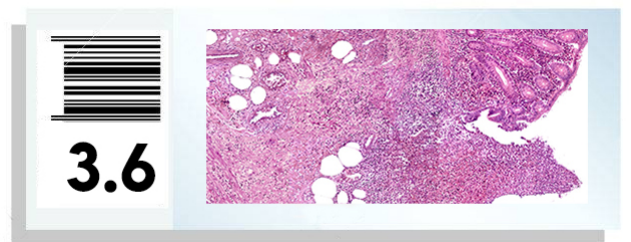

3.6 Apéndice - Apendicitis aguda

4.INMUNOPATOLOGÍA



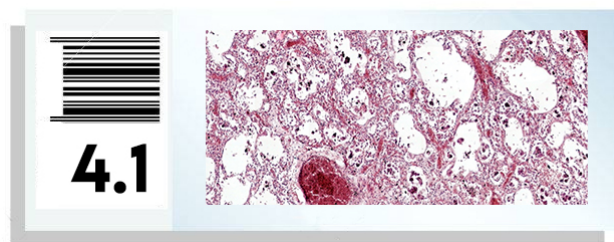

4.1 Pulmón - Neumonía por CMV



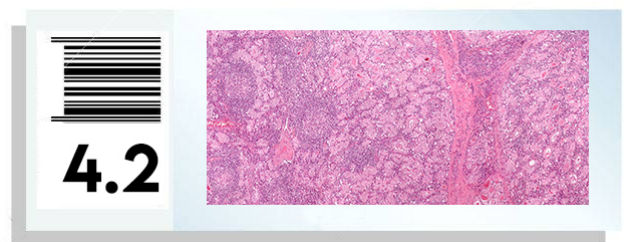

4.2 Tiroides - Tiroiditis de Hashimoto

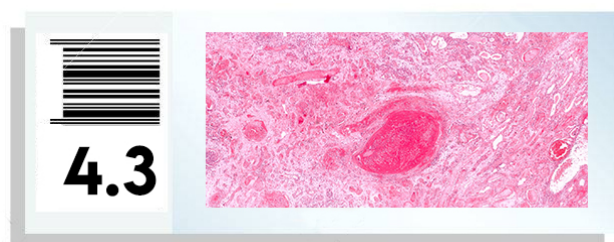

4.3 Riñón - Rechazo de trasplante

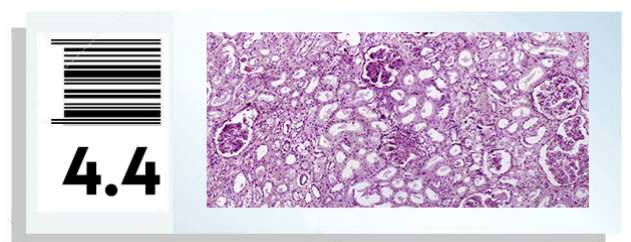

4.4 Riñón - Nefropatía Lúpica

5.PATOLOGÍA INFECCIOSA



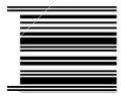

5.1



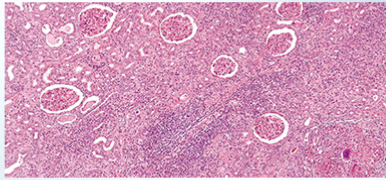

5.1 Riñón - Pielonefritis tuberculosa



5.2



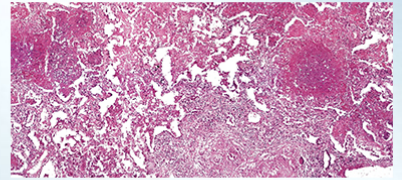

5.2 Pulmón - TBC miliar exudativa



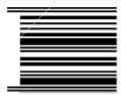

5.3



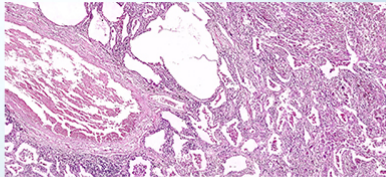

5.3 Pulmón – Paracoccidiomicosis



5.4



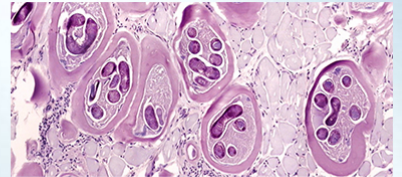

5.4 Lengua de rata - Triquinosis



5.5



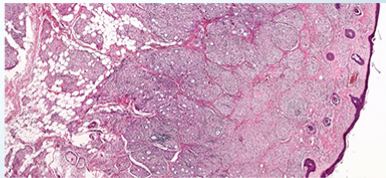

5.5 Piel - Lepra



5.6



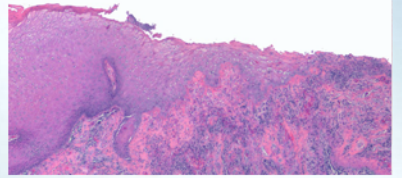

5.6 Piel - Chancro sifilítico

5.7

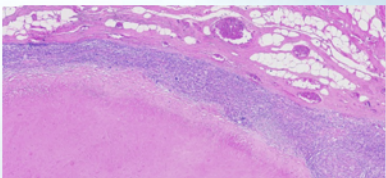

5.7 Ganglio – Necrosis caseosa

6.PATOLOGÍA AMBIENTAL Y DE LOS GRUPOS ETARIOS



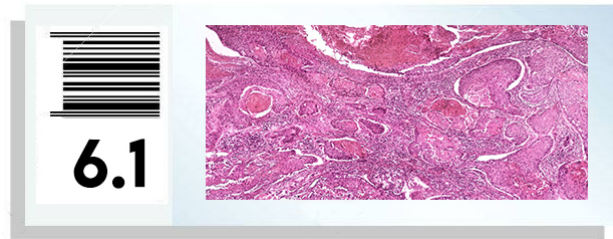

6.1 Pulmón - Carcinoma epidermoide



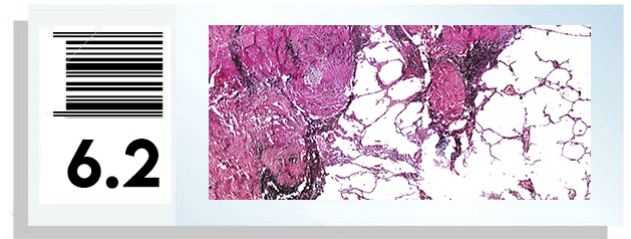

6.2 Pulmón - Silicosis



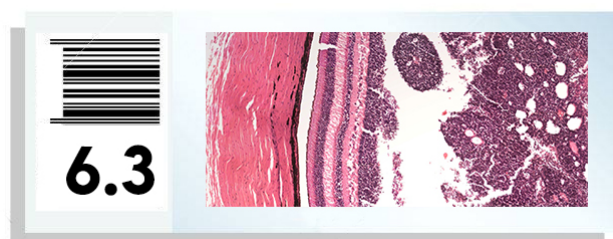

6.3 Ojo - Retinoblastoma

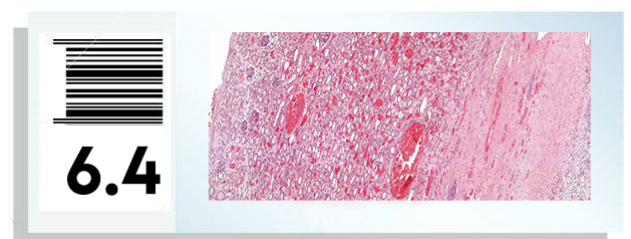

6.4 Riñón - Tumor de Wilms



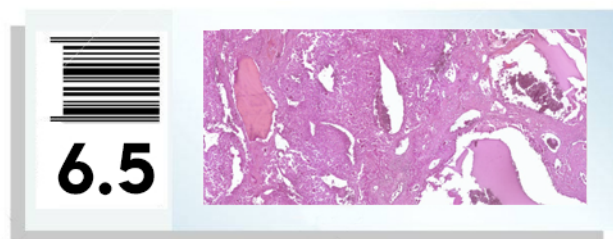

6.5 Hueso – Osteosarcoma

7.NEOPLASIA


7.1



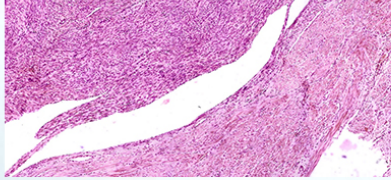

7.1 Útero – Leiomioma


7.2



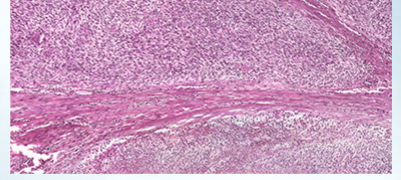

7.2 Estómago - Sarcoma mioblástico


7.3



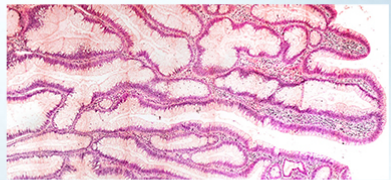

7.3 Recto – Adenoma


7.4



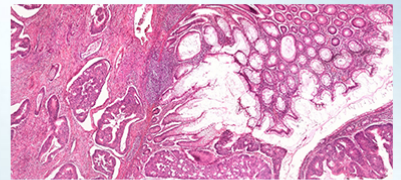

7.4 Colon - Adenocarcinoma


7.5



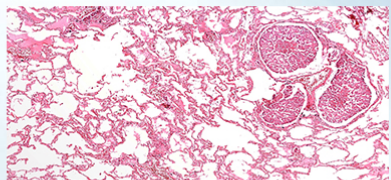

7.5 Pulmón - Linfangitis carcinomatosa


7.6



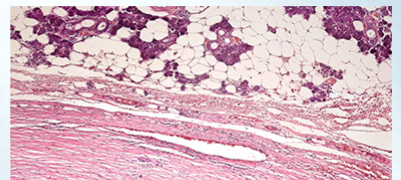

7.6 Glándula salival - Carcinoma anaplásico


7.7



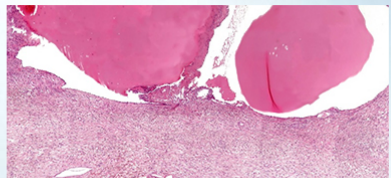

7.7 Ovario - Etruma ovárico


7.8



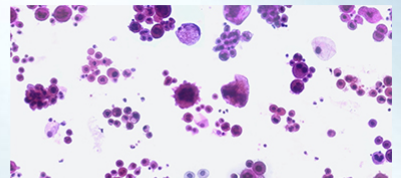

7.8 Líquido Ascítico - Citología